

ISSN: 2574 -1241 DOI: 10.26717/BJSTR.2020.27.004540

Pilomatricoma in a Case of Xeroderma Pigmentosum

Kaoutar Laamari*, Hanane Baybay, Samia Mrabat, Zakia Douhi, Sara Elloudi and Fatima Zahra Mernissi

Department of Dermatology, University Hospital Hassan II, Morocco

*Corresponding author: Kaoutar Laamari, Department of Dermatology, University Hospital Hassan II, Morocco

ARTICLE INFO	Abstract
Received: April 29, 2020	Citation: Kaoutar L, Hanane B, Samia M, Zakia D, Sara E, Fatima Zahra M. Pilomatrico-
Published: May 15, 2020	ma in a Case of Xeroderma Pigmentosum. Biomed J Sci & Tech Res 27(4)-2020. BJSTR. MS.ID.004540.

Clinical Image

Xeroderma pigmentosum (XP) is a genodermatosis characterized by pigmentary abnormalities, solar skin damage and cutaneous malignancies in the sun-exposed areas. The various skin tumors seen in XP include basal and squamous cell carcinomas, malignant melanomas and less commonly keratoacanthomas, angiomas, fibromas and sarcomas. Pilomatricoma is a benign neoplasm with differentiation towards the hair matrix and has been reported in a single case in association with XP [1]. We report

a new case for such an occurrence. A 9-year-old boy, a known case of familial XP presented with one nodular lesion, on the nose measuring 1 cm of four months duration (Figure 1). It was an erythematous, rounded nodule, firm in consistency and showed no overlying skin changes. In the dermoscopic view, we can find irregular white structures, some reddish homogeneous areas. There was no lymphadenopathy. This lesion was excised and sent for histopathological study and the diagnosis of pilomatricoma was made (Figure 2).

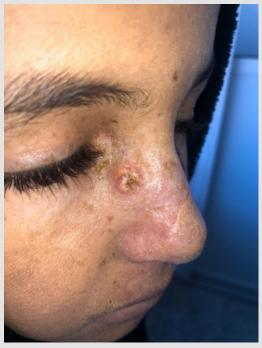

Figure 1: An erythematous, rounded nodule, firm in consistency and showed no overlying skin changes.

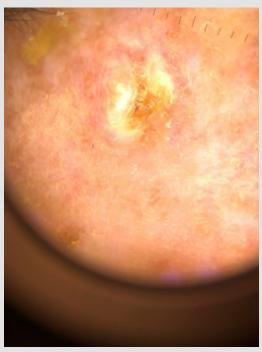

Figure 1: In the dermoscopic view, we can find irregular white structures, some reddish homogeneous areas.

References

1. Robbins JH, Kraemer KH, Lutzner MA, Festoff BW, Coon HG (1974) Xeroderma pigmentosum. An inherited disease with sun sensitivity, multiple cutaneous neoplasms and abnormal DNA repair. Ann Intern Med 80(2): 221-248.

ISSN: 2574-1241

DOI: 10.26717/BJSTR.2020.27.004540

Kaoutar Laamari. Biomed J Sci & Tech Res



This work is licensed under Creative Commons Attribution 4.0 License

Submission Link: https://biomedres.us/submit-manuscript.php



Assets of Publishing with us

- · Global archiving of articles
- Immediate, unrestricted online access
- Rigorous Peer Review Process
- Authors Retain Copyrights
- Unique DOI for all articles

https://biomedres.us/